

Case Quiz

A Rare Oro-Maxillo-Ocular Facial Cleft

Gendeh HS¹(✉), Imran FH², Mohammad Yunus MR¹, Kosai NR²

¹Department of Otorhinolaryngology, ²Department of Surgery, Faculty of Medicine, Universiti Kebangsaan Malaysia Medical Centre, Jalan Yaacob Latif, Bandar Tun Razak, 56000 Cheras, Kuala Lumpur, Malaysia.

Question

What is the abnormality shown below and the clinical considerations to be taken into account for the short and long term management of the patient?

Keywords: Cleft, congenital, palate, maxillary, oral



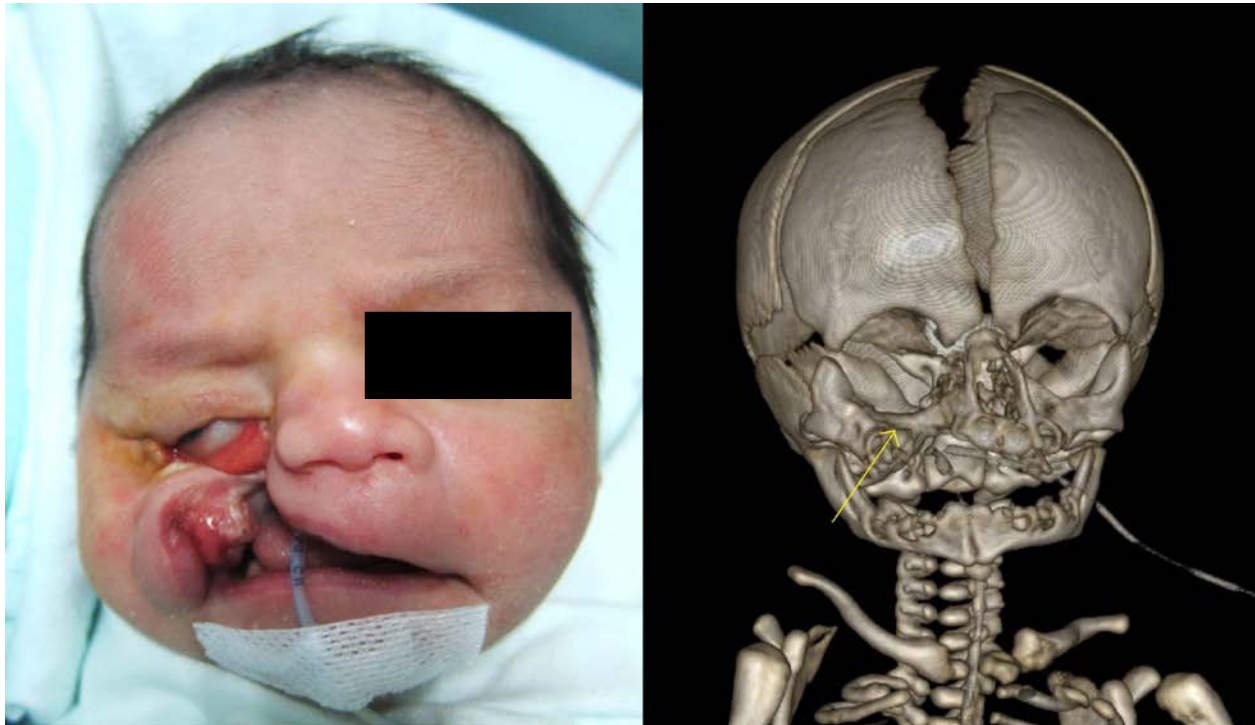

The response may be e-mailed to the address mentioned below. The correct answer along with the names of all correct entries will be published in the next issue of JSA.

E-mail: jsurg.academia@gmail.com

Correspondence:

Hardip S Gendeh, Department of Otorhinolaryngology, Faculty of Medicine, Universiti Kebangsaan Malaysia Medical Centre, Jalan Yaacob Latif, Bandar Tun Razak, 56000 Cheras, Kuala Lumpur, Malaysia. Tel: +603-91456202 Fax: +603-91456684 Email: hardip88@gmail.com